See discussions, stats, and author profiles for this publication at: https://www.researchgate.net/publication/285265986

Evaluation of cerebrum volume of children 1-5 years old

Article · January 2014

CITATIONS 2	;	READS 16	
8 autho	rs, including:		
6	Gokhan Cuce Necmettin Erbakan Üniversitesi 24 PUBLICATIONS 105 CITATIONS SEE PROFILE		Muzaffer Seker Necmettin Erbakan Üniversitesi 72 PUBLICATIONS 844 CITATIONS SEE PROFILE
	Mehmet Tugrul Yılmaz Necmettin Erbakan Üniversitesi 28 PUBLICATIONS 73 CITATIONS SEE PROFILE		

Some of the authors of this publication are also working on these related projects:

Morphometric analysis of multidetector CT angiography of the celiac trunk and branches View project

Assessment of spermatozoa morphology under light microscopy with different histologic stains and comparison of morphometric measurements View project

Evaluation of cerebrum volume of children 1-5 years old.

Gokhan Cuce¹, Muzaffer Seker², Serpil Kalkan¹, Aydan Canbilen¹, Mehmet Emin Sakarya³, Hasan Cuce¹, Mehmet Tugrul Yılmaz², Orhan Ozbek³

¹University of Necmettin Erbakan, Faculty of Meram Medicine, Department of Histology and Embryology, Konya; Turkey

²University of Necmettin Erbakan, Faculty of Meram Medicine, Department of Anatomy, Konya, Turkey ³University of Necmettin Erbakan, Faculty of Meram Medicine, Department of Radiology, Konya, Turkey

Abstract

Total brain volume and regional brain size can vary in men and women. Sexual dimorphism between the male and female brain starts in the fetal period under the influence of genetic and hormonal factors. In addition, the newborn brain begins to change in terms of both brain volume and morphology. In the present study, we evaluated gender-related changes in brain volume in children 1–5 years old. Magnetic resonance images of 30 healthy children aged 1–5 years old (15 male, 15 female) were obtained from the Department of Radiology, Meram School of Medicine, University of Necmettin Erbakan. The Cavalieri method and point-counting were used to determine the brain hemisphere volumes from these images. The mean volumes of the right cerebrum in female and male children were 423.26 ± 110.62 cm³ and 456.43 ± 161.39 cm³, respectively, and those of the left cerebrum were 416.41 ± 103.51 cm³ and 460.42 ± 154.99 cm³, respectively. There were no significant differences in cerebrum hemisphere volumes between male and female children 1–5 years old (P > 0.05).

Keywords: Cavalieri, Cerebrum, Volume, Gender, Stereology, Children

Accepted May 03 2014

Introduction

There has been a great deal of interest in brain volume for more than a century. In early studies, brains were placed in a liquid and the brain volume was calculated from the amount of liquid displaced [1]. Newer noninvasive imaging methods, such as computed tomography (CT), magnetic resonance imaging (MRI), radiography, sonography and scintigraphy have since been used to calculate the volumes of organs [2]. The use of CT and MRI has brought about a radical change in the *in vivo* assessment of morphological structures and substructures of the brain [3]. MRI has better tissue contrast than CT [4], and it is possible to obtain accurate and precise volume measurements using *in vivo* MRI of the brain and substructures [3].

Stereological approaches while evaluating volume and volume components provide more information about volume relations of the components of structures [5]. One of the stereological approaches is the Cavalieri principle, which provides information on the volumes of organs and substructures. In this method, two-dimensional slices

Biomed Res- India 2014 Volume 25 Issue 4

taken parallel to each other are used. The distance between slides is set to equal and random slices are taken at the beginning of sectioning. These features are provided by MRI [6].

Total brain volume, brain weight, and regional brain size can vary in men and women. Sexual dimorphism between male and female brains begins in the fetal period under the influence of genetic and hormonal stimuli [7]. In addition, the newborn brain also changes in terms of brain volume and morphology during further development [8]. The present study evaluated age- and gender-related changes in brain volume in children aged 1–5 years.

Material and Methods

Subjects

MRIs of 30 healthy children aged 1–5 years old (15 male, 15 female) were obtained from the Department of Radiology, Meram School of Medicine, University of Necmettin Erbakan (Figure 1A and 2A). The study protocols were reviewed and approved by the Institutional Ethics Committee (Number 20122–05).

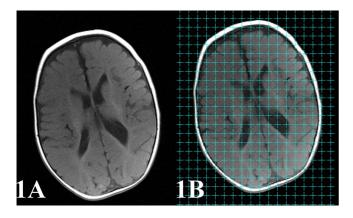

Figure 1 A: MRI of a 2-year-old female's brain. B: MRI of a 2-year-old female's brain with a grid of 0.6 cm.

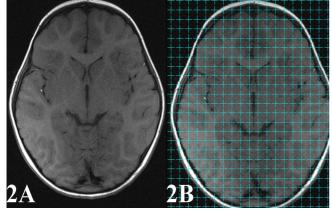

Figure 2 A: MRI of a 4-year-old female's brain . 2B: MRI of a 4-year-old female's brain with a grid of 0.6 cm.

MRI Protocol

MRI was performed using a 1.5 Tesla system (Magnetom Symphony; Siemens, Erlangen, Germany), which has a high-performance three-axis gradient system. Each brain was scanned in the horizontal plane with a slice thickness of 5 mm at intervals of 5 mm. Brain volume was estimated using the Cavalieri principle and the pointcounting method. The same sections were used for both volume estimation methods.

Stereology

Total brain volumes and those of the right and left hemispheres were calculated using the Cavalieri principle and point-counting method. Brain volume was estimated from MRIs at a section thickness of 5 mm. These images were transferred to a computer and analyzed using the program ImageJ. The surface area of each section was calculated using a grid (d = 0.6 cm) (Figure 1B and 2B), and total brain volume was estimated using the following formula:

 $V = t \times [((SU) \times d)/SL]^2 \times \Sigma P$

where t is the section thickness (including interval) of consecutive sections, SU is the scale unit of the printed

Cuce/Seker/Kalkan/Canbilen/Sakarya/Cuce/Yilmaz/Ozbek

film, d is the distance between the test points of the grid, SL is the measured length of the scale printed on the film, and P is the total number of points hitting the sectioned cut surface areas of the brain.

All of the points correspond to brain tissue collected for each section and then total brain volume was calculated using the above formula. The point-counting method has a coefficient of error (CE) and was calculated using formulas for CE in Microsoft Excel. CE values were 0.01–0.014 for each sample.

Results

Left and right hemispheres were evaluated in the total study population and separately in males and females (Table 1). The results of intragroup analysis indicated that there were no significant differences in these measurements between males, females, and the total study population (P > 0.05).

Table 1. Intragroup statistical analyses of measured values for males, females, and the total study group (P >0.05).

		Ν	Value	Р
Male	Rıght	15	456.43±161.39	0.63
Wale	Left	15	460.42±154.99	
Female	Rıght	15	423.26±110.62	0.12
Female	Left	15	416.41±103.51	
Total Brain	Rıght	15	439.84±136.99	0.75
Total Brain	Left	15	438.40±23.99	

Table 2. Intergroup analyses of the right and left measurements of males, females, and the total study *group* (P > 0.05).

		Ν	Value	Р
Male	Rıght	15	456.43±161.39	0.51
Male	Left	15	423.26±110.62	
Female	Rıght	15	460.42±154.99	0.36
remale	Left	15	416.41±103.51	0.50
Total Brain	Rıght	15	916.83±314.84	0.36
Τοιαι Βrain	Left	15	839.67±213.63	0.50

Intergroup analyses of the right and left measurements of males, females and the total study group indicated no significant differences in cerebrum hemisphere volumes (Table 2) (P > 0.05).

Discussion and Conclusion

Human brain size varies greatly between individuals, and a variety of factors play roles in this variation. Gender and body size are factors associated with brain size, and can affect the maximum size of an individual's brain [9].

Biomed Res- India 2014 Volume 25 Issue 4

Evaluation of cerebrum volume of children 1-5 years old.

An individual's brain size is thought to be very closely related to body size. Volume measurements of neural structures are greater in males than in females as males generally have a larger body size. In a previous study, brain and cerebellum volumes were higher in males than females but the differences were not statistically significant [5].

The brain volumes of males were 8.7% greater than those of females between the ages of 4 and 18 in one previous study [10]. Similarly, an 8% increase in cerebellum volume was found in males, but there were no significant differences in the volumes of total brain, right hemisphere, or left hemisphere according to age in either sex [10].

The difference in male and female cerebellar size may be due to the influence of sex hormones [2]. Section volumes obtained from the brain, cerebellum, and brainstem provide an index of the volumetric relationships of anatomical brain structures [5]. This measurement index can be used as a standard in further clinical and functional studies [7]. Volume measurements obtained from MRIs are now widely used in research on neurological and psychiatric disorders, such as Alzheimer's disease, epilepsy, and schizophrenia [4].

The results of the present study did not reveal any significant differences in brain volume between male and female children 1–5 of age. These observations indicate that the cerebrum volume of children in this age group is not significantly affected by gender. This may be because hormones have not reached sufficient levels to trigger differences in body size in children that have yet to reach puberty. This study will be useful as basic information for further clinical and morphometric studies.

Acknowledgements

All authors participated to the study.

References

- García-Fiñana M, Cruz-Orive LM, Mackay CE, Pakkenberg B, Roberts N. Comparison of MR imaging against physical sectioning to estimate the volume of human cer ebral compartments. Neuroimage 2003; 18: 505-516.
- 2. Sahin B, Mazonakis M, Akan H, Kaplan S, Bek Y. Dependence of computed tomography volume measurements upon section thickness: an application to human dry skulls. Clin Anat 2008; 21: 479-485.

- 3. Acer N, Sahin B, Usanmaz M, Tatoğlu H, Irmak Z. Comparison of point counting and planimetry methods for the assessment of cerebellar volume in human using magnetic resonance imaging: a stereological study. Surg Radiol Anat 2008; 30: 335-339.
- Jelsing J, Rostrup E, Markenroth K, Paulson OB, Gundersen HJ, Hemmingsen R, Pakkenberg B. Assessment of in vivo MR imaging compared to physical sections in vitro – a quantitative study of brain volumes using stereology. Neuroimage 2005; 26: 57-65.
- 5. Ekinci N, Acer N, Akkaya A, Sankur S, Kabadayi T, Sahin B. Volumetric evaluation of the relations among the cerebrum, cerebellum and brain stem in young subjects combination of stereology and magnetic resonance imaging. Surg Radiol Anat 2008; 30: 489-494.
- 6. Sahin B, Ergur H. Assessment of the optimum section thickness fort he estimation of liver volume using magnetic resonance images: astereological gold standard study. Eur J Radiol 2006; 57: 96-101.
- Pearlson GD, Marsh L. Structural brain imaging in schizophrenia: a selective review. Biol Psychiatry 1999; 46: 627-649.
- Ghosh SS, Kakunoori S, Augustinack J, Nieto-Castanon A, Kovelman I, Gaab N, Christodoulou JA, Triantafyllou C, Gabrieli JD, Fischl B. Evaluating the validity of volume-based and surface based brain image registration for developmental cognitive neuroscience studies in children 4 to 11 years of age. Neuroimage 2010; 53: 85-93.
- 9. Bas O, Acer N, Mas N, Karabekir HS, Kusbeci OY, Sahin B. Stereological evaluation of the volume and volume fraction of intracranial structures in magnetic resonance images of patients with Alzheimer's disease. Ann Anat 2009; 191: 186-195.
- 10. Giedd JN, Snell JW, Lange N, Rajapakse JC, Casey BJ, Kozuch PL, et al. Quantitative magnetic resonance imaging of human brain development: ages 4-18. Cereb Cortex 1996; 6: 551-560.

Correspondence to:

Gökhan Cüce University of Necmettin Erbakan Faculty of Meram Medicine Department of Histology and Embryology Morphology Building, First Floor Konya; Turkey.